

UPPER ANTERIOR CROWDING



Amayra Dental



1



BEFORE



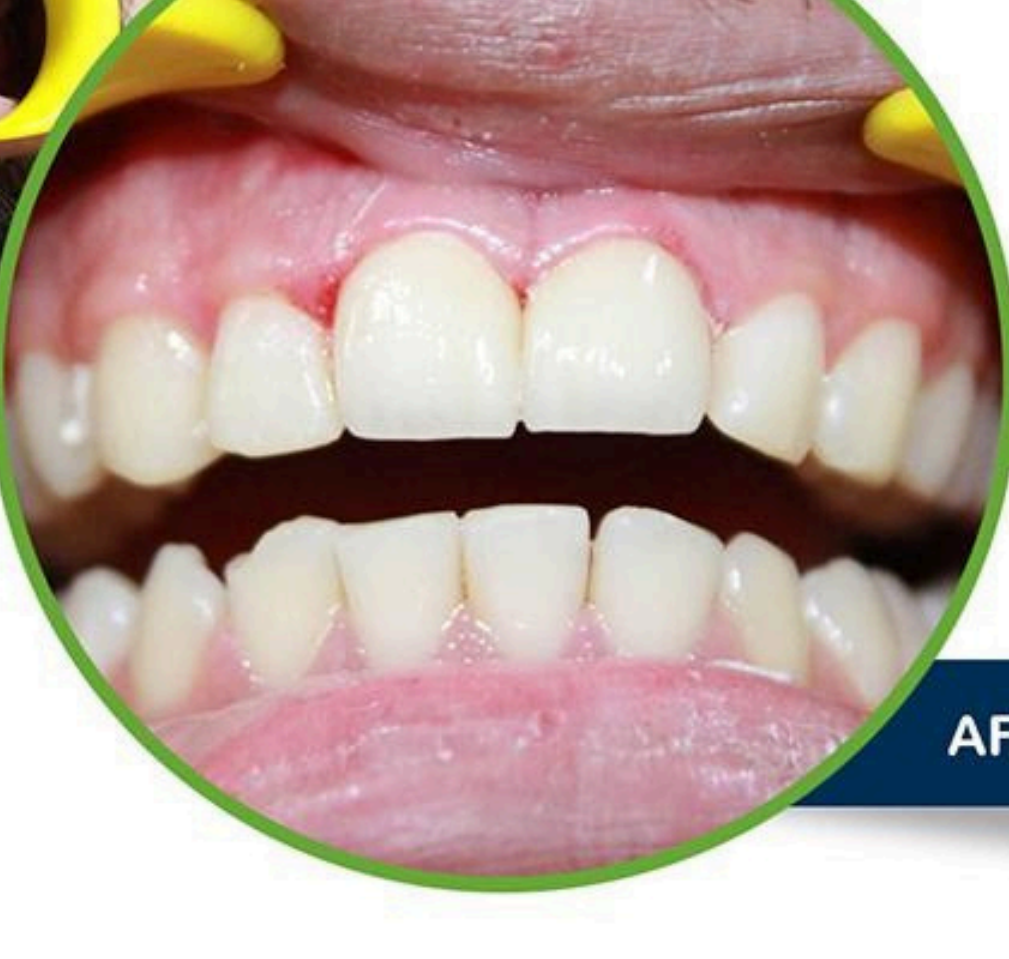

AFTER



2



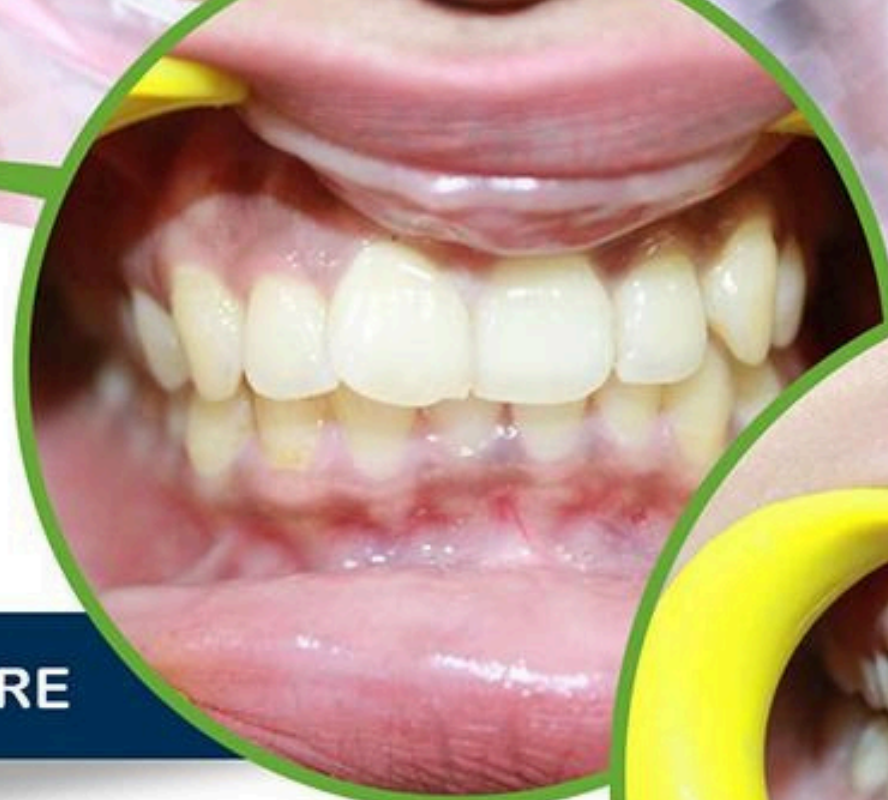

BEFORE



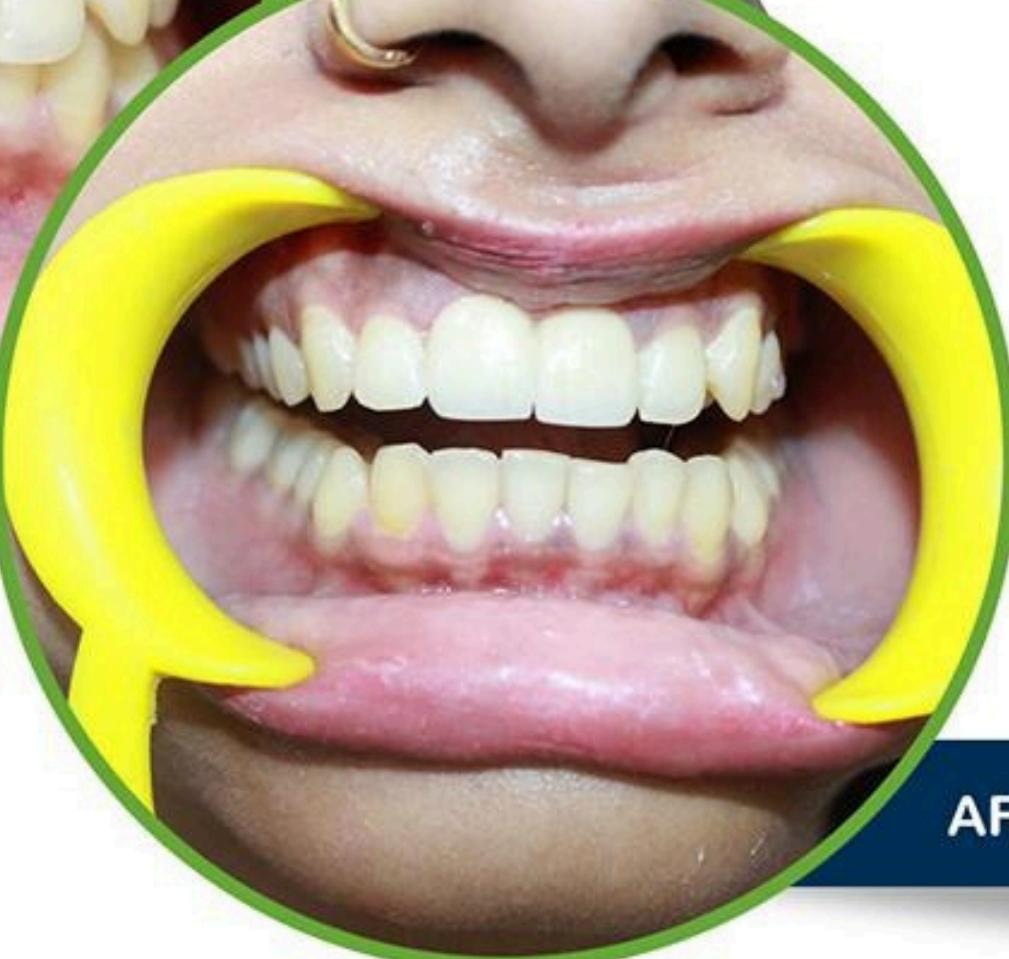

AFTER



3



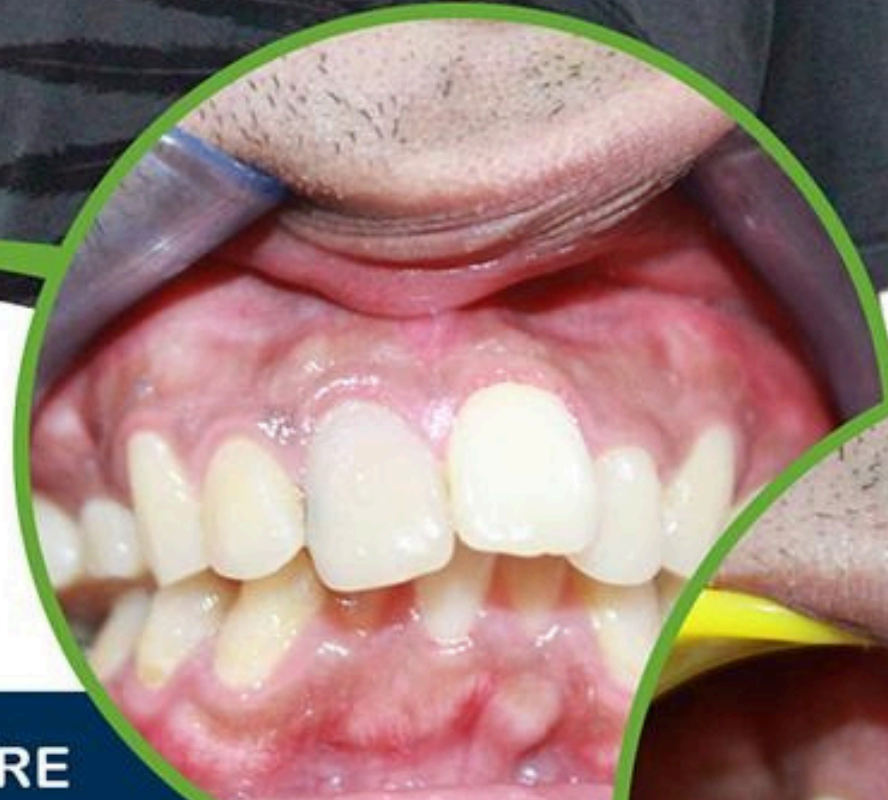

BEFORE



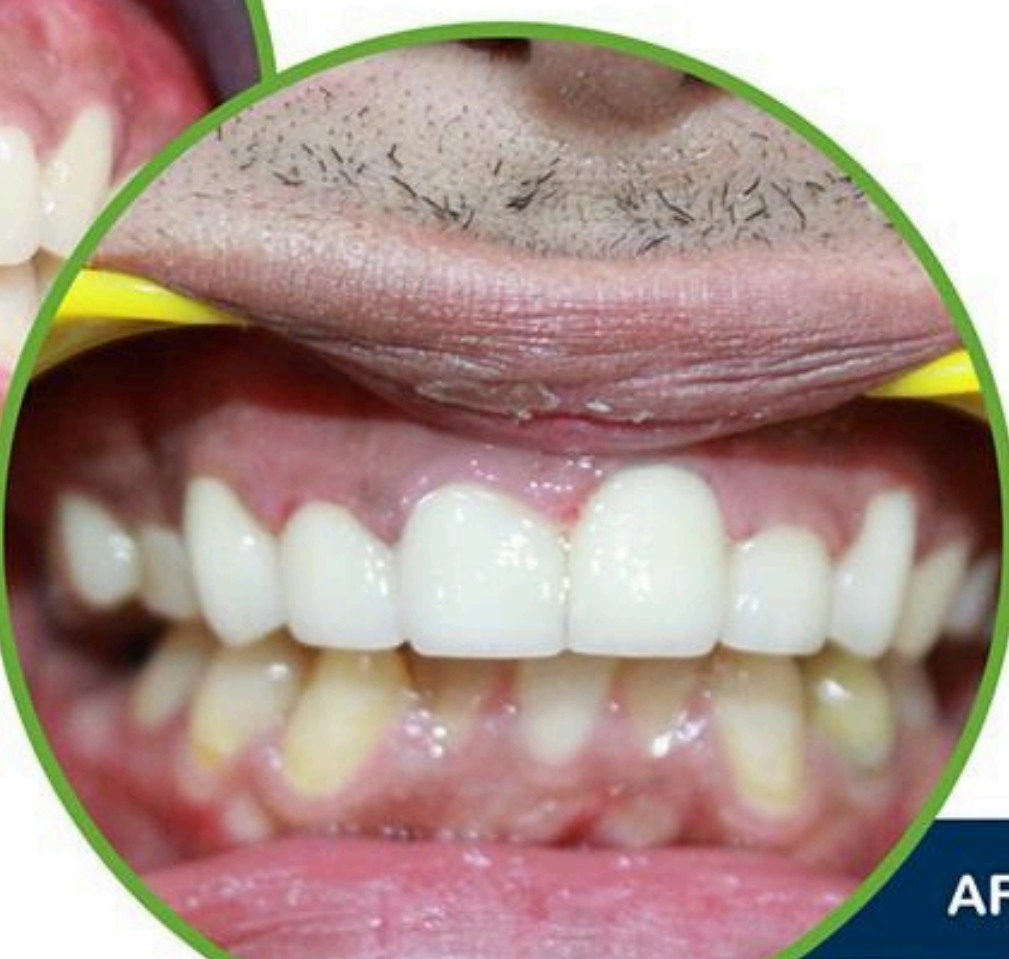

AFTER



4



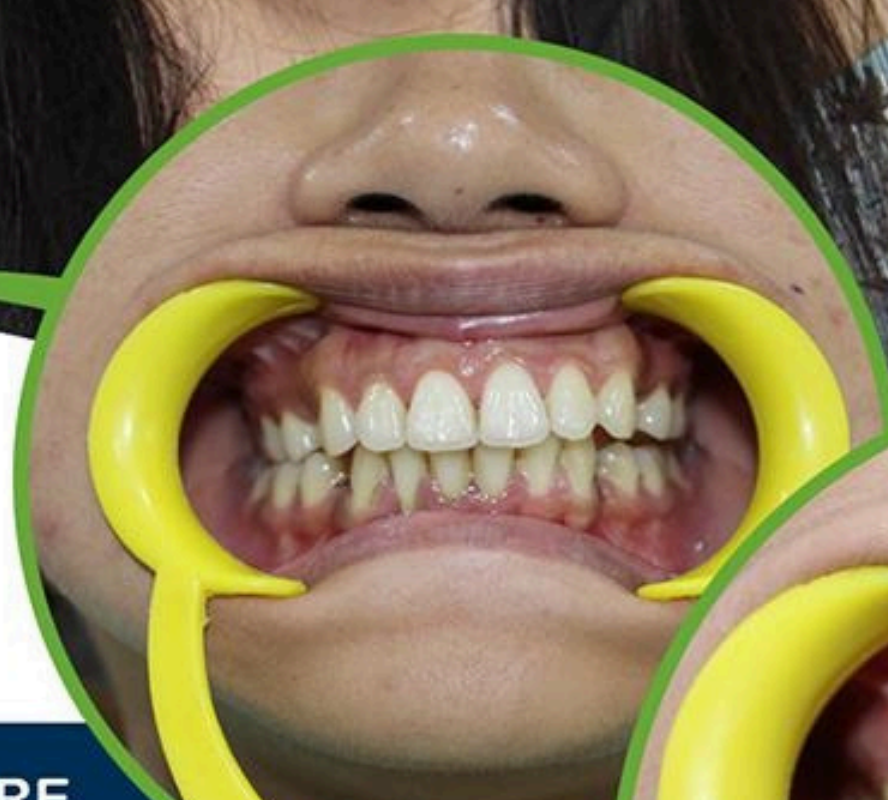

BEFORE



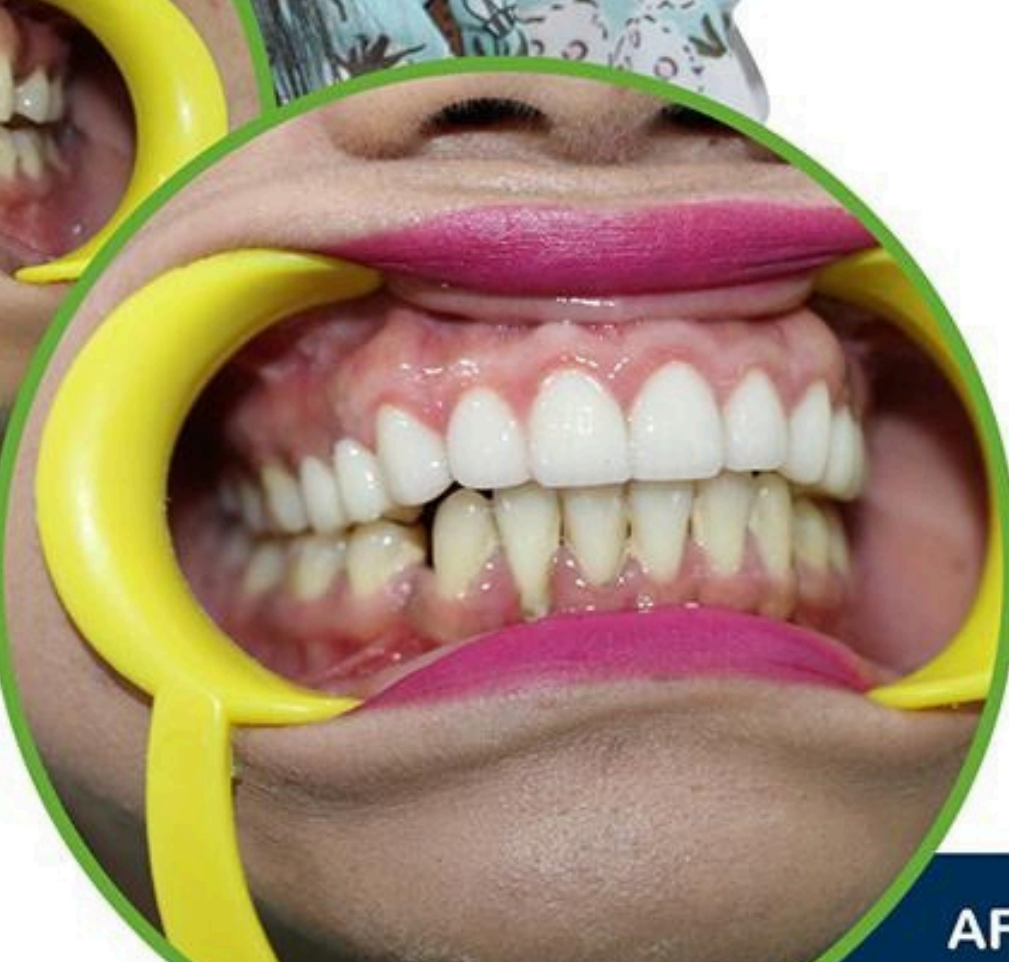

AFTER



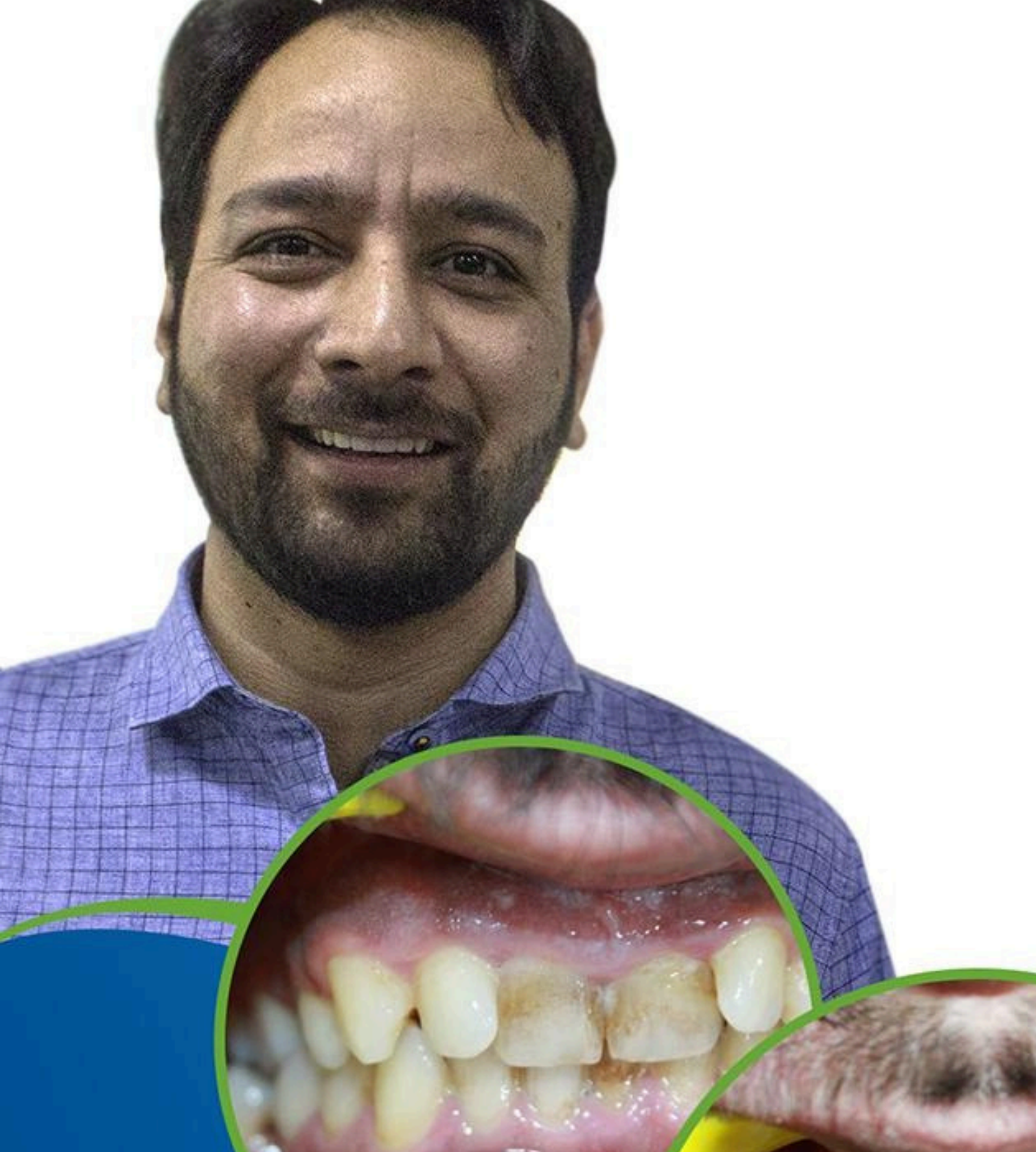

5



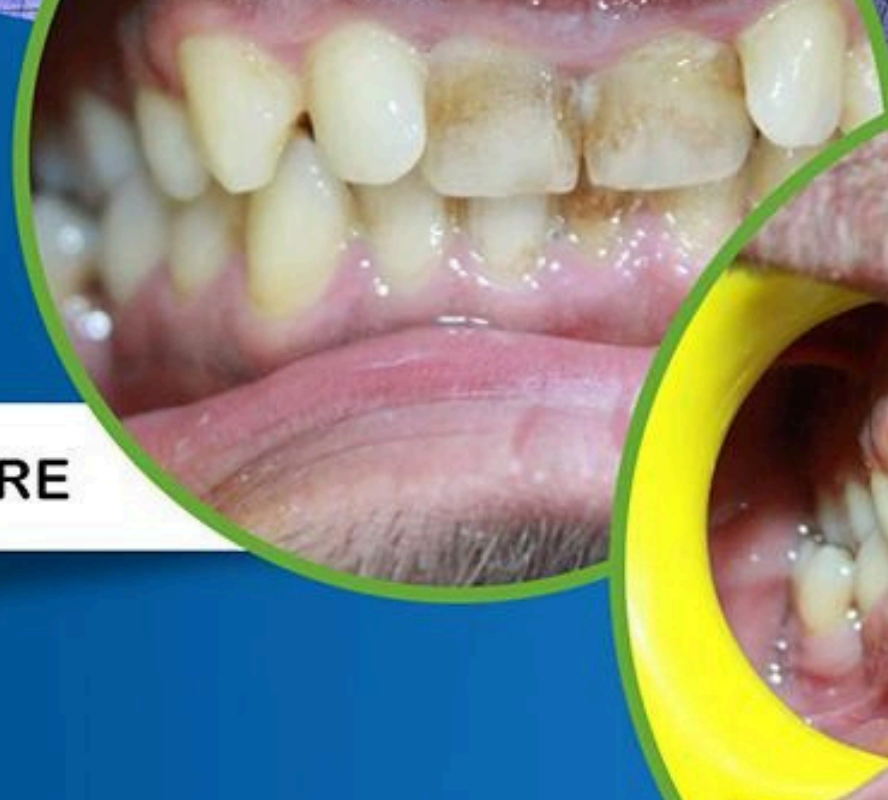

BEFORE



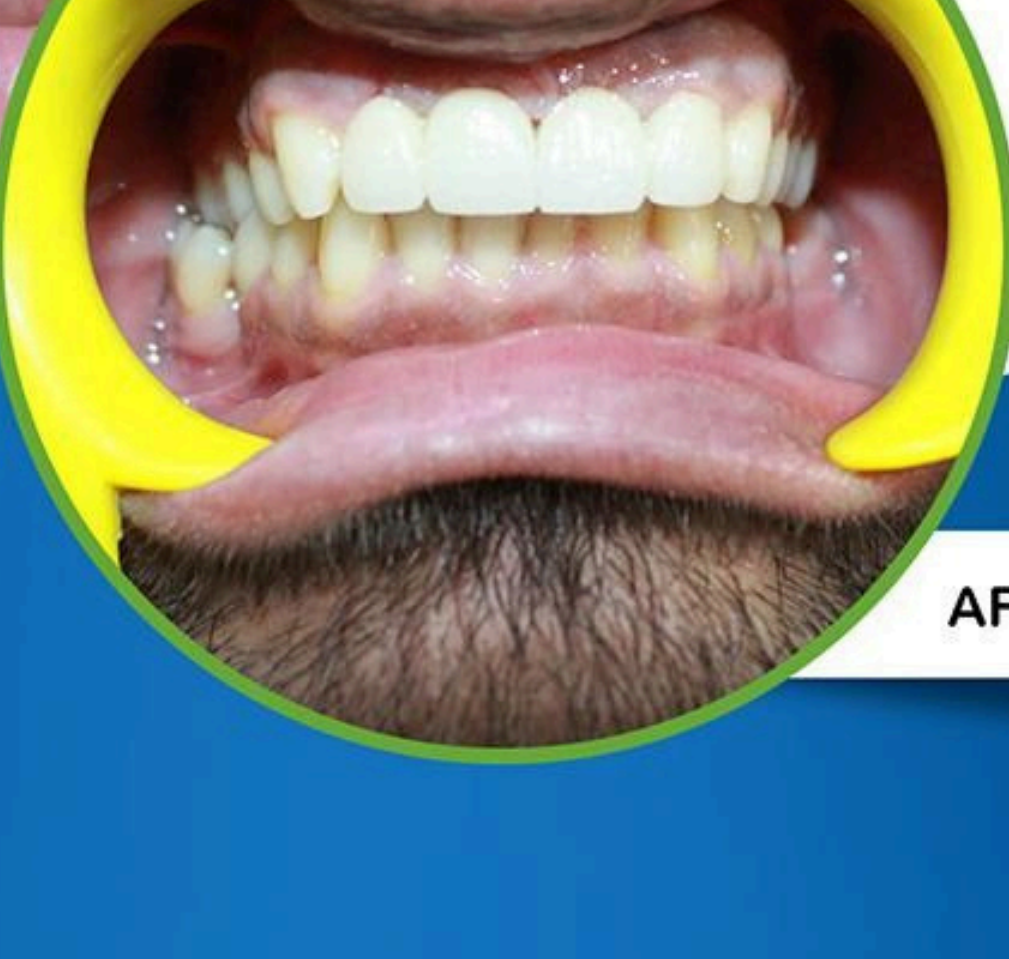

AFTER